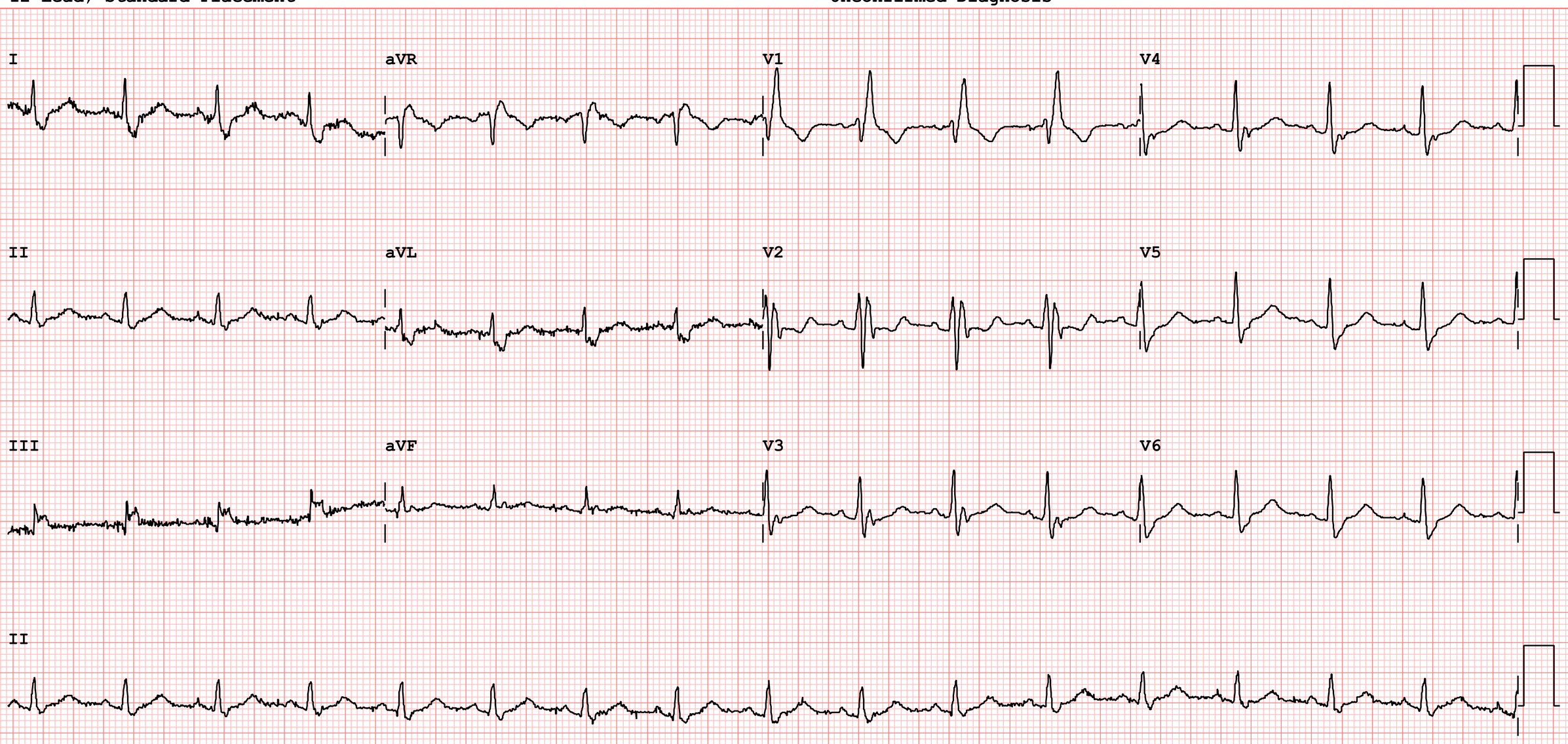
BUSSA SAMBAIAH 20/11/2020 18:20:02

62 Years Male SRINIVASA HEART CENTRE,HNK,WGL.

Rate	98	. SINUS RHYTHM	normal P axis, V-rate 50- 99
RR	612	. RIGHT BUNDLE BRANCH BLOCK	QRSd>120, terminal axis(90,270)
PR	131		
QRSD	136		
QT	363		
QTcB	464		
QTcF	428		
--AXIS--			
P	35		
QRS	53		
T	28		

- ABNORMAL ECG -

12 Lead; Standard Placement Unconfirmed Diagnosis



Device: Speed: 25 mm/sec Limb: 10 mm/mV Chest: 10.0 mm/mV F 60~ 0.15-150 Hz 100B CL P?